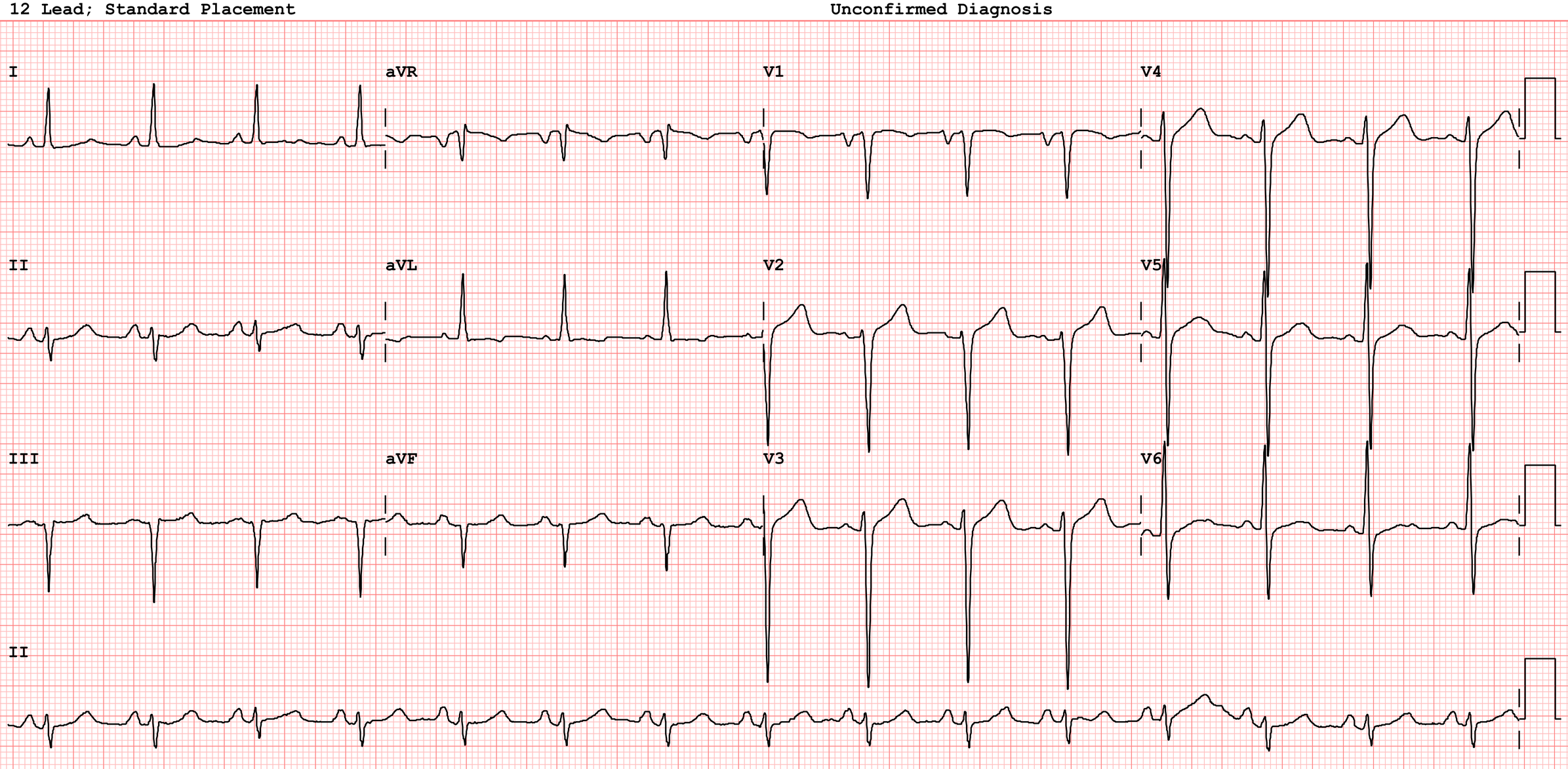
DUSHETTI VENKATARAMANA 23/11/2021 09:56:56

41 Years Male SRINIVASA HEART CENTRE,HNK,WGL.

Rate	89	. SINUS RHYTHM.....normal P axis, V-rate 50- 99
RR	674	. PROBABLE LEFT ATRIAL ENLARGEMENT.....P >50mS, <-0.10mV V1
PR	143	. ABNORMAL R-WAVE PROGRESSION, LATE TRANSITION.....QRS area<0 in V5/V6
QRSD	94	. LEFT VENTRICULAR HYPERTROPHY.....multiple LVH criteria
QT	343	. INFERIOR INFARCT, OLD.....Q >35mS, II III aVF
QTcB	418	. ST ELEVATION, CONSIDER ANTERIOR INJURY.....ST >0.15mV, V1-V5
QTcF	391	
--AXIS--		
P	54	
QRS	-35	
T	78	

- ABNORMAL ECG -

12 Lead; Standard Placement Unconfirmed Diagnosis



Device: Speed: 25 mm/sec Limb: 10 mm/mV Chest: 10.0 mm/mV F 60~ 0.15-150 Hz 100B CL P?